



# International Journal of Childhood and Development Disorders

E-ISSN: 2710-3943

P-ISSN: 2710-3935

IJCDD 2021; 2(1): 05-06

© 2021 IJSA

[www.rehabilitationjournals.com](http://www.rehabilitationjournals.com)

Received: 05-11-2020

Accepted: 23-12-2020

**Yakira Niedospial**

Department of Internal  
Medicine, Mohammed V  
University, Avenue des  
Nations Unies, Agdal, Rabat  
Morocco

**Correspondence**

**Yakira Niedospial**

Department of Internal  
Medicine, Mohammed V  
University, Avenue des  
Nations Unies, Agdal, Rabat  
Morocco

## Henoch-Schonlein Purpura: Unusual manifestation of hepatitis a

**Yakira Niedospial**

### Abstract

Henoch-Schonlein purpura is a systemic IgA vasculitis that affects small vessels. It is characterized by cutaneous purpura associated with joint, abdominal and/or renal involvement. It is common in children and its etiology remains the result of immune complex reaction to various antigens, its association with viral hepatitis A unusual.

We report the case of a 12-year-old girl who developed cholestatic jaundice secondary to viral hepatitis A. Two weeks after her admission she presented with slender purpuric tasks of the lower limbs associated with arthralgia and abdominal pain. Histological study of skin biopsy confirmed the diagnosis of Henoch-Schonlein purpura. The evolution was spontaneously favorable.

This case highlights the fortuitous association of Henoch-Schonlein purpura and hepatitis A.

**Keywords:** Henoch-Schonlein Purpura, Cholestatic jaundice, Hepatitis A

### Introduction

Henoch-Schonlein purpura is the most common systemic vasculitis of children that affects small vessels<sup>[1]</sup>. It is characterized by a predominant purpura in sloping areas, accompanied by arthralgia and/or arthritis of the large joints, abdominal pain and renal involvement<sup>[2]</sup>. The cause is not well, but is thought to result from an immune complex response to various antigenic stimuli. The combination of Henoch-Schonlein purpura and viral hepatitis A infection has been described exceptionally in childhood<sup>[3,4]</sup>. The relationship between these two conditions, however, remains unclear: accidental association, "trigger" role or etiopathogenic factor. We report an observation of Henoch-Schonlein purpura that occurred during an acute infection with viral hepatitis A.

### Case Presentation

A 12-year-old girl, admitted for acute abdominal pain with no particular medical history she reported vomiting, anorexia, fatigue, dark urine, and jaundice. Clinical exam found normal anthropometric measurements. The patient was afebrile, with a blood pressure at 115/56 mm Hg, and heart rate at 77 beats/min. The abdominal examination was normal; the liver and the spleen were not palpable. The rest of the physical examination was normal.

Biological assays showed hyperleukocytosis at 15203/mm<sup>3</sup> (59% lymphocytes and neutrophils at 41%), hemoglobin at 9g /dl, red blood cells at 4.1 10<sup>6</sup>/mm<sup>3</sup>, VGM at 70.2 μ<sup>3</sup>, 21.9μg TCMH, 31.9% MCHC, and platelet count at 544 10<sup>3</sup>/mm<sup>3</sup>. Hepatic cytolysis with SGOT at 1299UI/l and SGPT at 880IU/l. Total and direct bilirubin level respectively at 155 and 110μmol/l, alkaline phosphatase at 290IU/l, a prothrombin level at 42.9%; kaolin cephalin time at 30 seconds (control at 25 seconds); blood glucose level at 4.9 mmol/l, a cholesterolemia at 4 mmol/l; hypertriglyceridemia at 3.45mmol/l, urea at 4.2 mmol and creatininemia at 71μmol/l.

Hepatitis A serology was positive for IgM (IgM anti-HAV). Serology of Hepatitis B (antigen HBS, antibodyHBC), hepatitis C (antibodyHCV) and EBV (IgM VCA and IgG VCA) were negative. The diagnosis of hepatitis A was retained. Two weeks later, the patient expressed *purpuric* and *infiltrated* lesions of the lower limbs (Figure1) intensified by orthostatism associated to arthralgia and abdominal pain. The urine test strip didn't find proteinuria nor hematuria. The cryoglobulinemia test was negative. Skin biopsy showed a leukocytoclastic vasculitis.

After a follow-up of 6 months, the patient did not present other episodes of Henoch-Schonlein purpura or any renal impairment.

## Discussion

In our case report, the diagnosis of Henoch-Schonlein purpura is retained on the basis of clinical characteristic (purpura, arthritis, and digestive manifestations) and histological findings (leucocytoclastic vasculitis on the cutaneous biopsy). The recent character of the viral hepatitis A infection is, for its part, authenticated by the presence of IgM controlled twice. The first case of Henoch-Schonlein purpura associated with viral hepatitis A has been reported in the literature by Garty [3]. Four other cases (three boys and one girl) have been reported since that date [4, 5].

The mean age of these cases was 10.4 years and all had symptoms of viral hepatitis A associated with cutaneous manifestations of Henoch Schonlein purpura. Extrahepatic manifestations during viral hepatitis occur in 15 to 20% of patients and take variable aspects. These events are reported much more frequently with hepatitis B than with hepatitis A and C [6]. Their physiopathology is not yet known but they would, for most authors, be the clinical expression of an autoimmune disorder.

The combination of Henoch-Schonlein purpura with hepatitis B or C is known despite its rarity [7, 8]. However, the association of Henoch-Schonlein purpura with hepatitis A remains exceptional since only five cases are reported to date.

This case report highlights the unusual association of Henoch- Schonlein purpura and viral hepatitis A. the diagnosis of Henoch- Schonlein was retained on the basis of the American College of Rheumatology (ACR) criteria: age < 20 years, palpable purpura, acute abdominal pain, polynuclear infiltration of the vascular wall and perivascular at biopsy. These criteria do not include immunofluorescence data. This one typically shows during the Henoch-Schonlein a deposit of IgA in vessel walls. But, during hepatitis A, there is usually a deposit of IgM [4, 9].



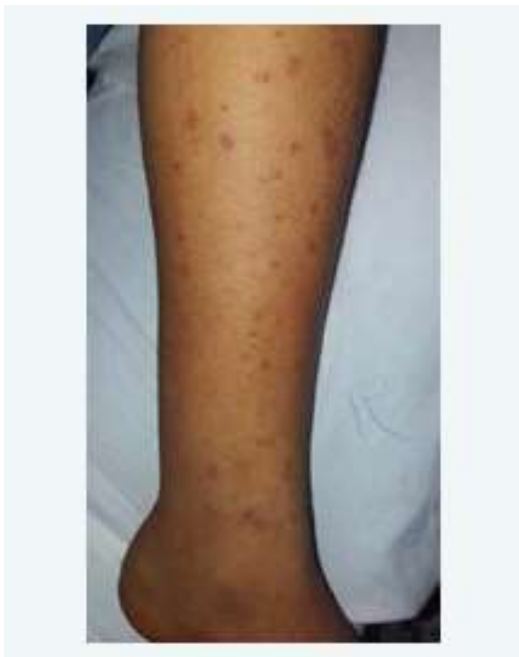

**Fig 1:** Purpuric and infiltrated lesions

IgA vascular deposits found in other cases of Henoch-Schonlein purpura associated with hepatitis B or C are rare. Indeed, the deposits in cases associated with hepatitis B, correspond to immune complexes containing the HBS

antigen, anti-HBs IGMs, IGGs, complement fractions C3 and C4 [10, 11].

## Conclusion

In summary, we believe that hepatitis A infection may be associated with Henoch-Schonlein purpura. Hepatitis A essay should be established in every children with elevated transaminase levels especially in developing countries where hepatitis A is common.

## References

1. Jennette CJ, Milling DM, Falk RJ. Vasculitis affecting the skin. *Arch Dermatol.* 1994;130:899-906.
2. Piette WW. What is Schönlein-Henoch purpura and why should we care? *Arch Dermatol.* 1997;133:515-518.
3. Garty BZ, Danon YL, Nitzan M. Schoenlein-Henoch purpura associated with hepatitis A infection. *Am J Dis Child.* 1985;139:547.
4. Slek I, Kalayci AG, Gok F, Muslu A. Henoch-Schonlein purpura associated with hepatitis A infection. *Pediatr Int.* 2003;45:114-116.
5. Mohan N, Karkra S. Henoch schonlein purpura as an extra hepatic manifestation of hepatitis A. *Indian Pediatr.* 2010;47:448.
6. Jones AM, Warken K, Tying SK. The cutaneous manifestations of viral hepatitis. *Dermatol Clin.* 2002;20:233-247.
7. Maggiore G, Martini A, Grifeo S, De Giacomo C, Scotta MS. Hepatitis B virus infection and Schonlein-Henoch purpura. *Am J Dis Child.* 1984;138:681-682.
8. Frankum B, Katelaris CH. Hepatitis C infection and Henoch-Shonlein purpura. *Aust N Z J Med.* 1995;25:176.
9. Bani-Sadr F, Gueit I, Humbert G. Vasculitis related to hepatitis A vaccination. *Clin Infect Dis.* 1996;22:596.
10. Maggiore G, Martini A, Grifeo S, De Giacomo C, Scotta MS. Hepatitis B virus infection and Schonlein-Henoch purpura. *Am J Dis Child.* 1984;138:681-682.
11. Stemerowicz R, Moller B, Lobeck H, Oertel J, Hopf U. Schoenlein-Henochpupura in chronic HbsAG-positive hepatitis. *Immun Infekt.* 1988;16:12-15.